

Metastasiertes Karzinosarkom der Mamma

Falldemonstration

weiblich 56 Jahre alt

PE Karzinosarkom der Mamma (nach
Immunhistologie)

Mamma-Amputat + axill. Lymphknoten

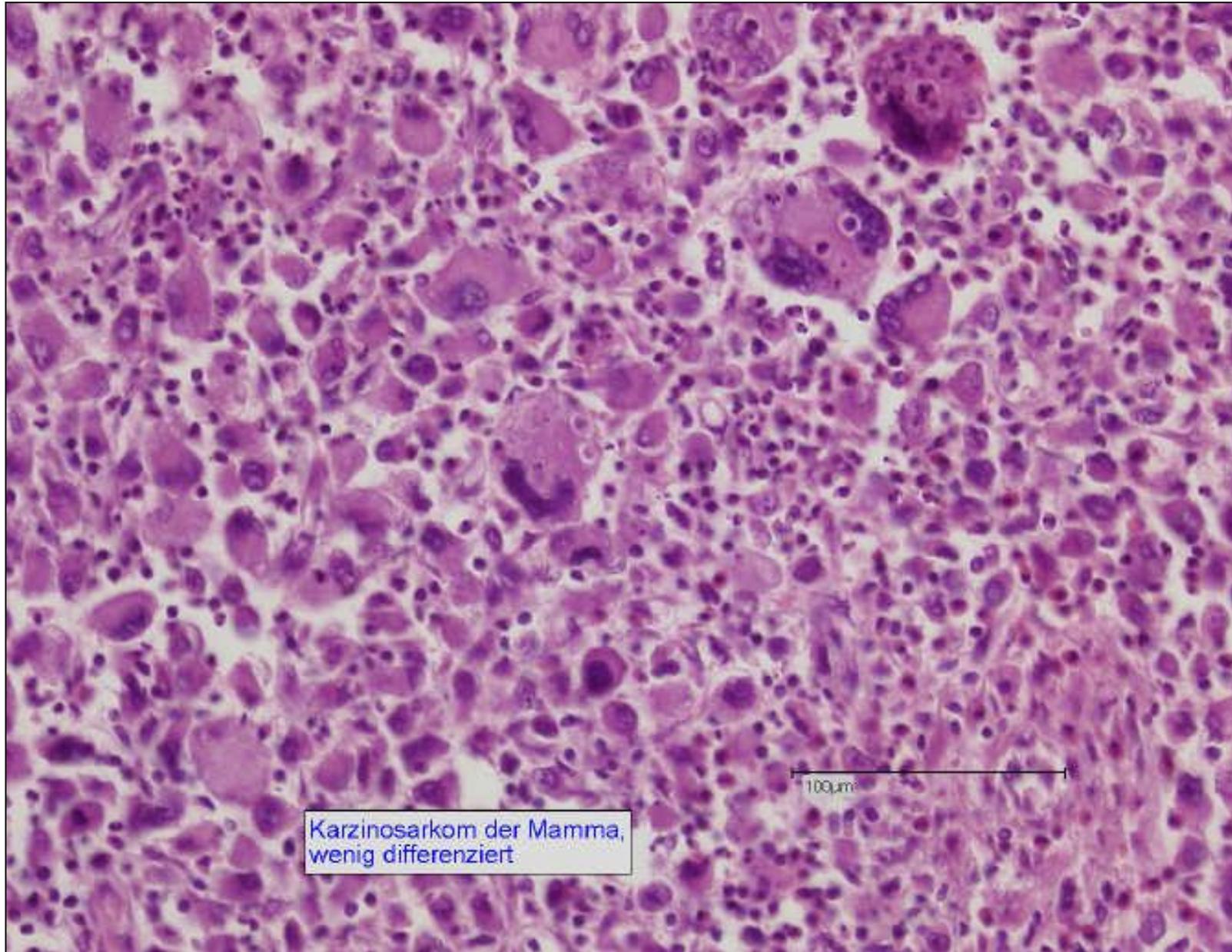

Karzinosarkom der Mamma,
wenig differenziert



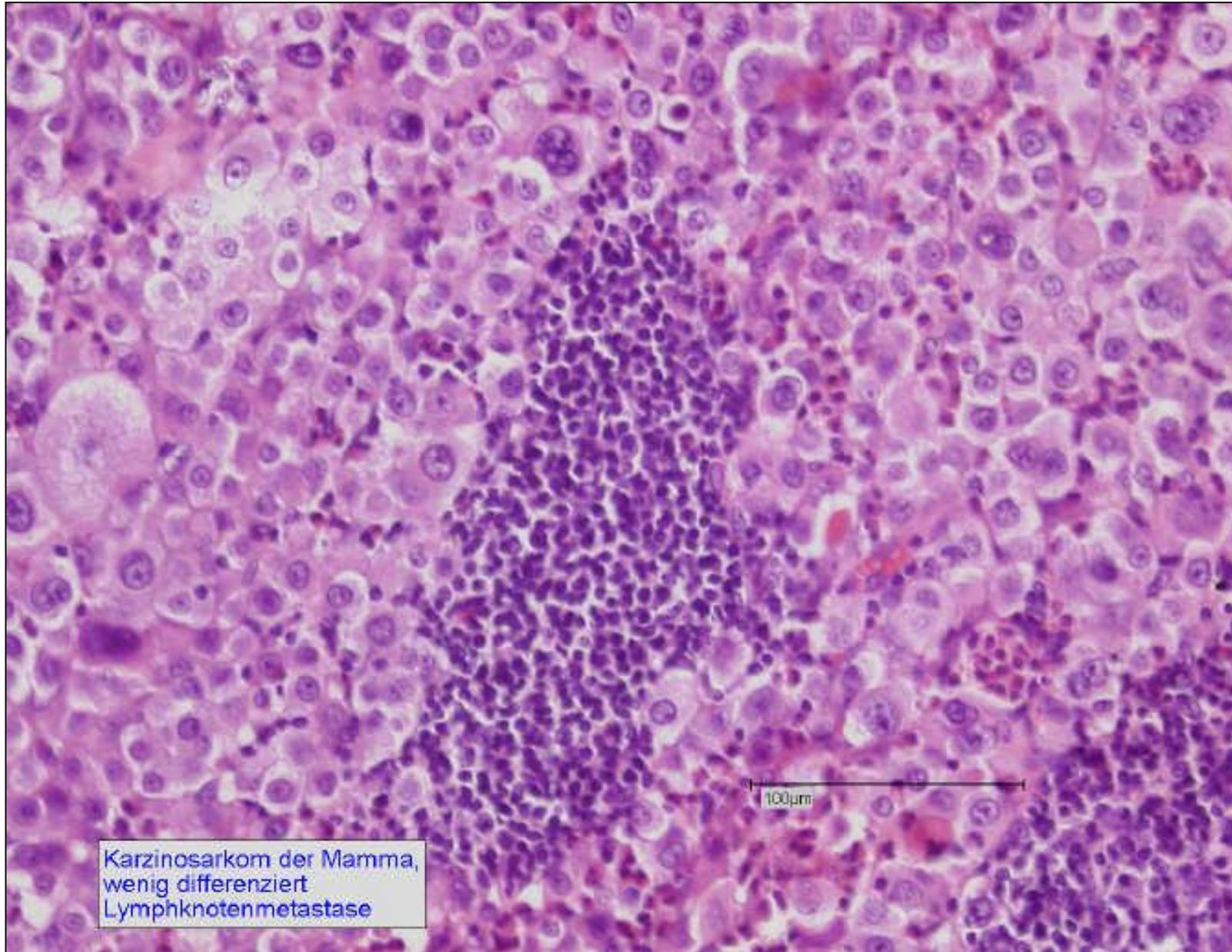

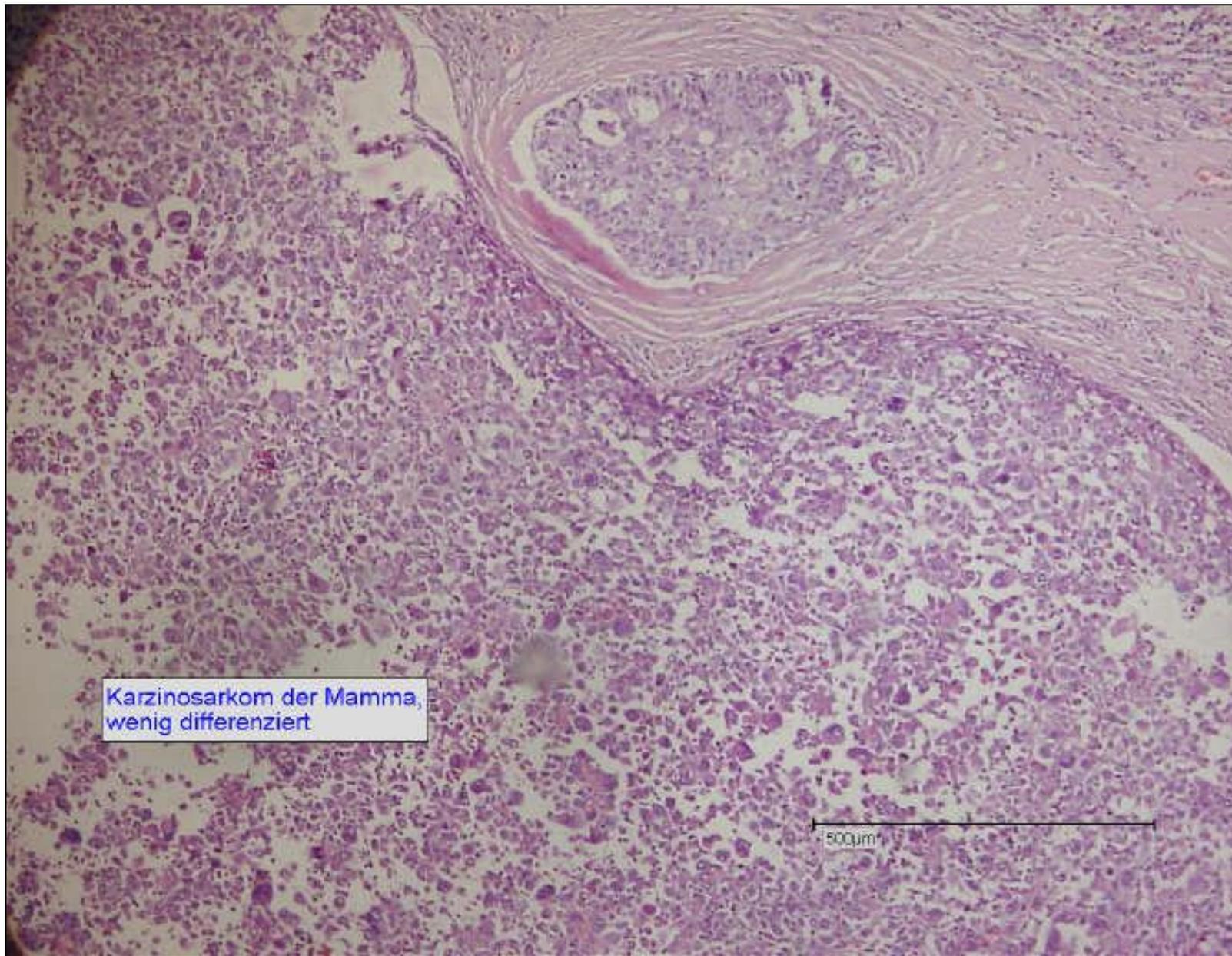

Karzinosarkom der Mamma,
wenig differenziert

500µm



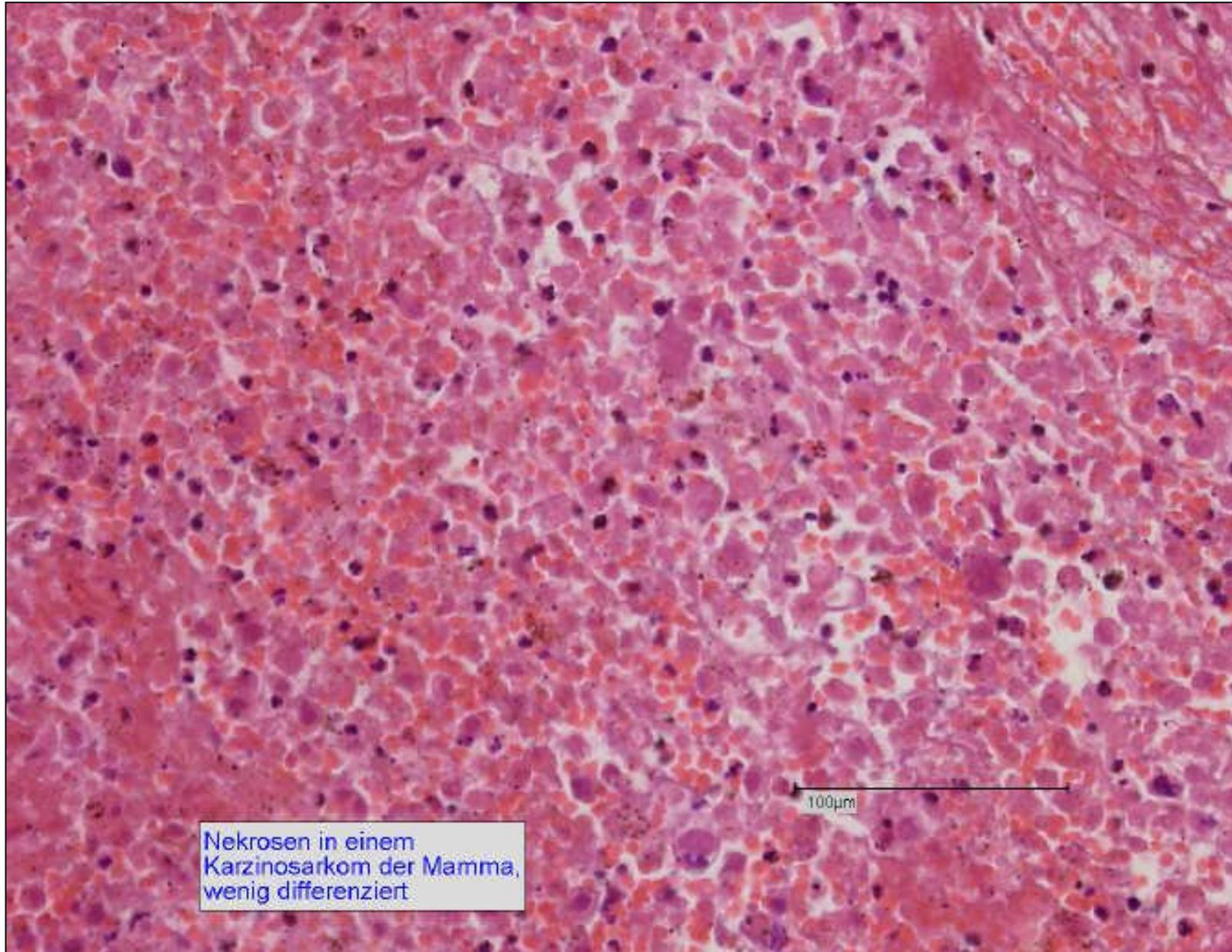

Nekrosen in einem
Karzinosarkom der Mamma,
wenig differenziert

100µm



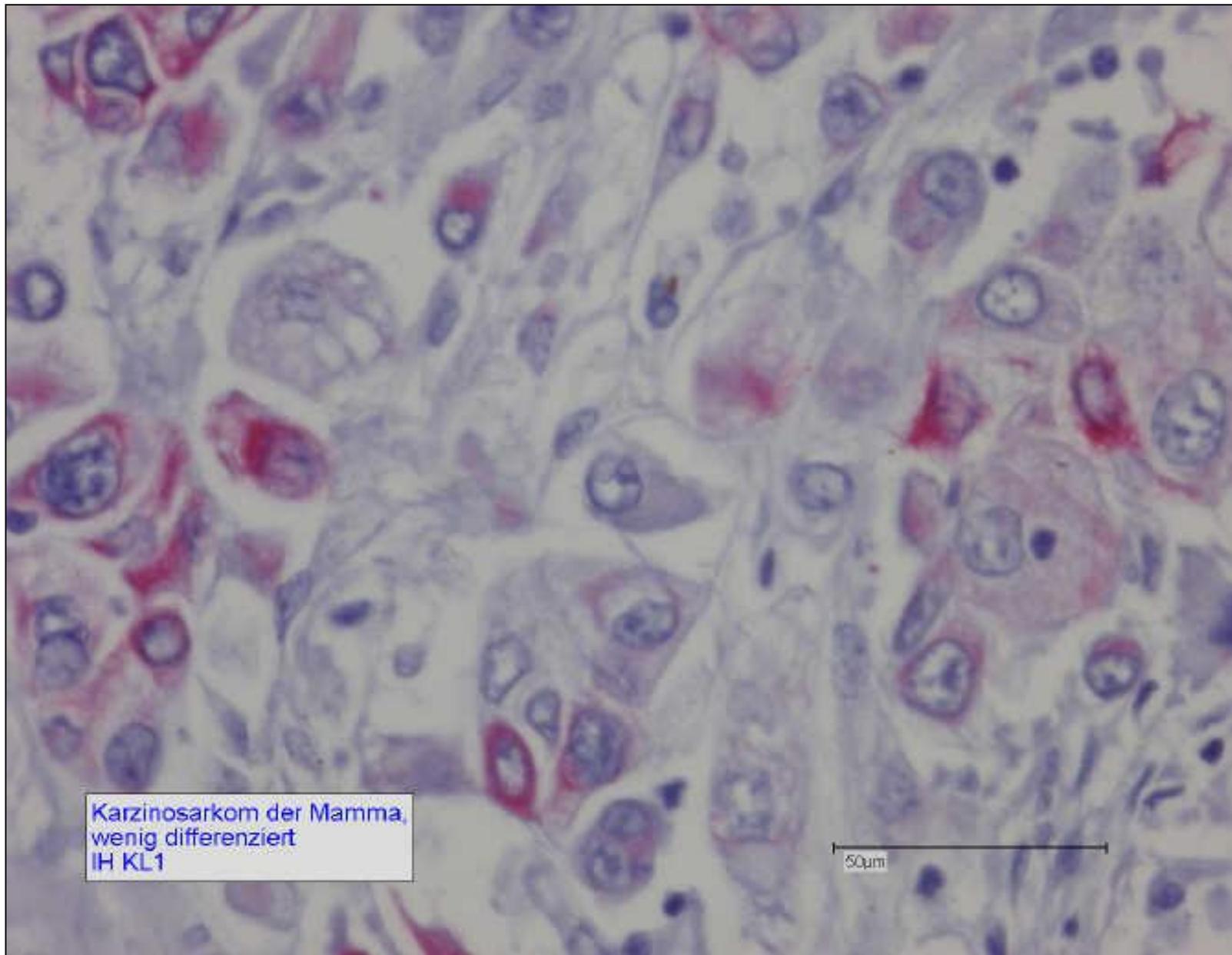

Karzinom der Mamma,
wenig differenziert
IH KL1

50µm



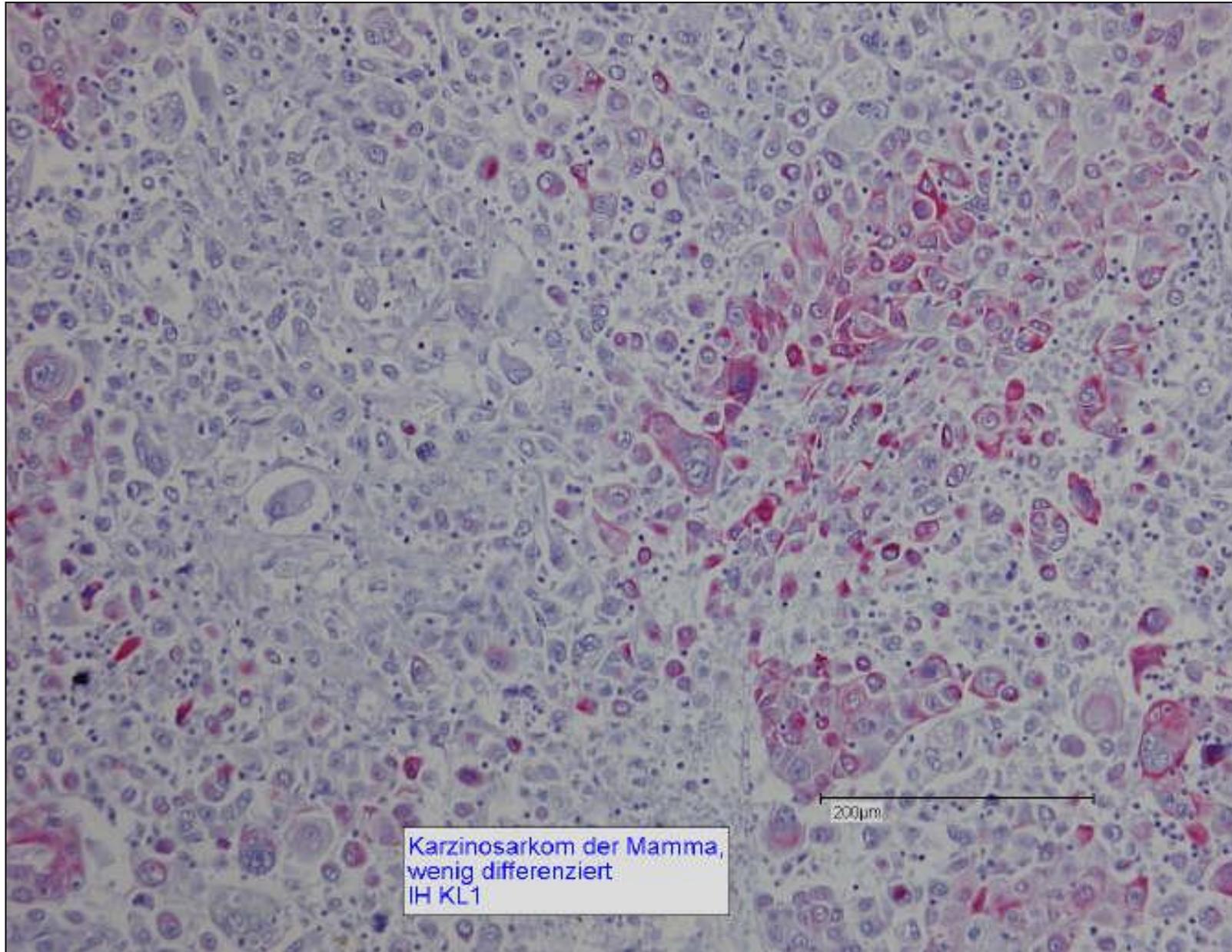

Karzinom der Mamma,
wenig differenziert
IH KL1



Karzinosarkom der Mamma,
wenig differenziert
IH Vimentin

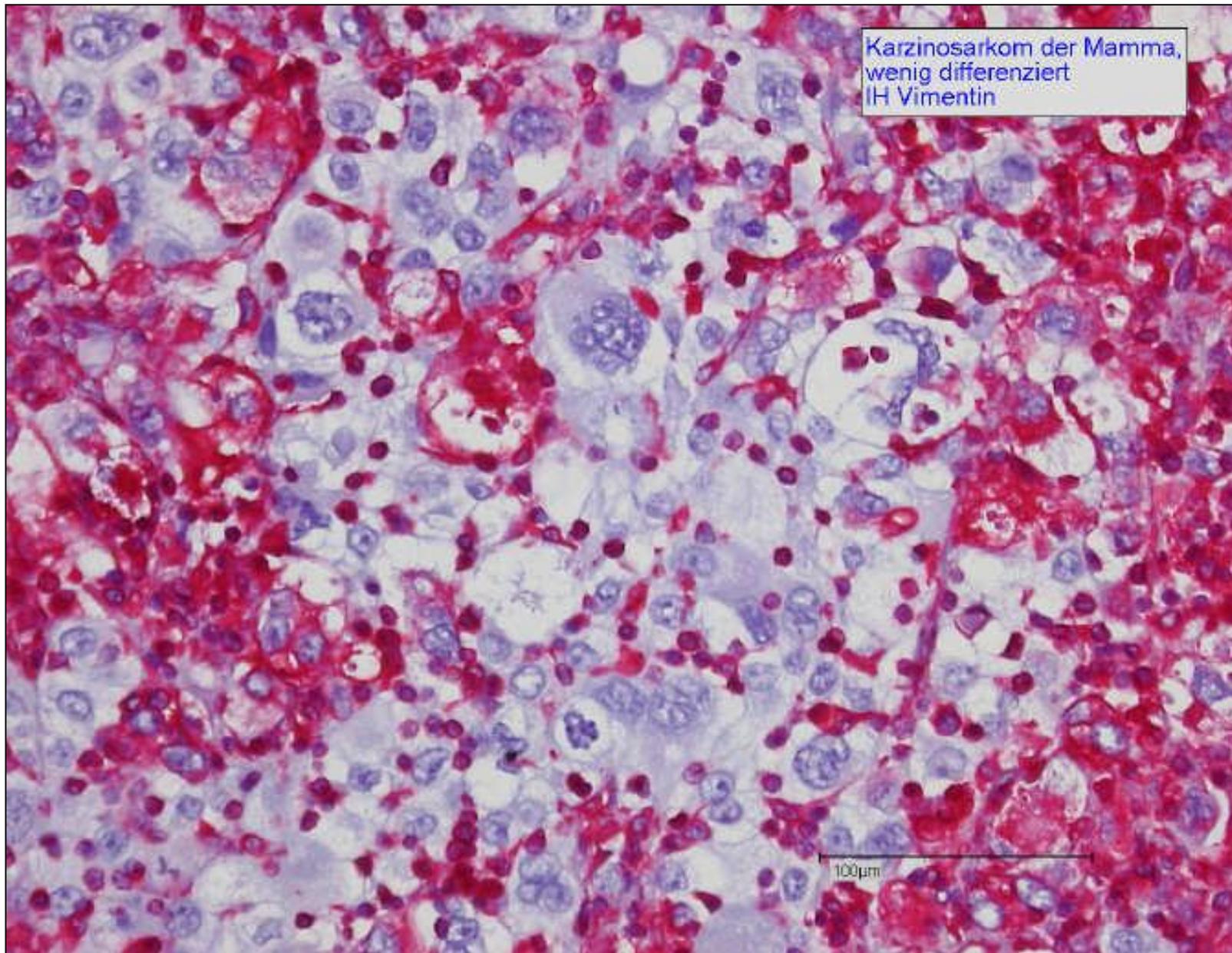

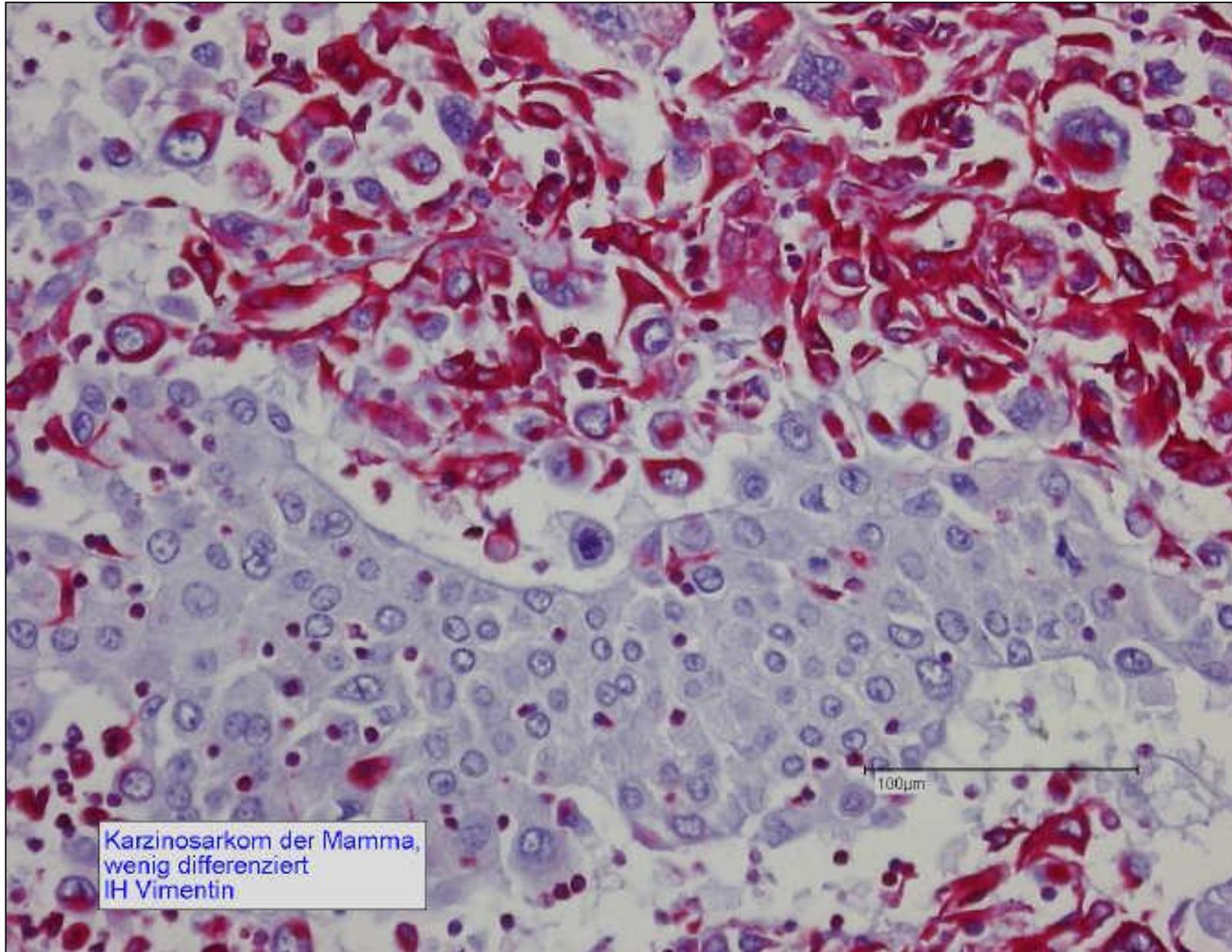

Karzinom der Mamma,
wenig differenziert
IH Vimentin



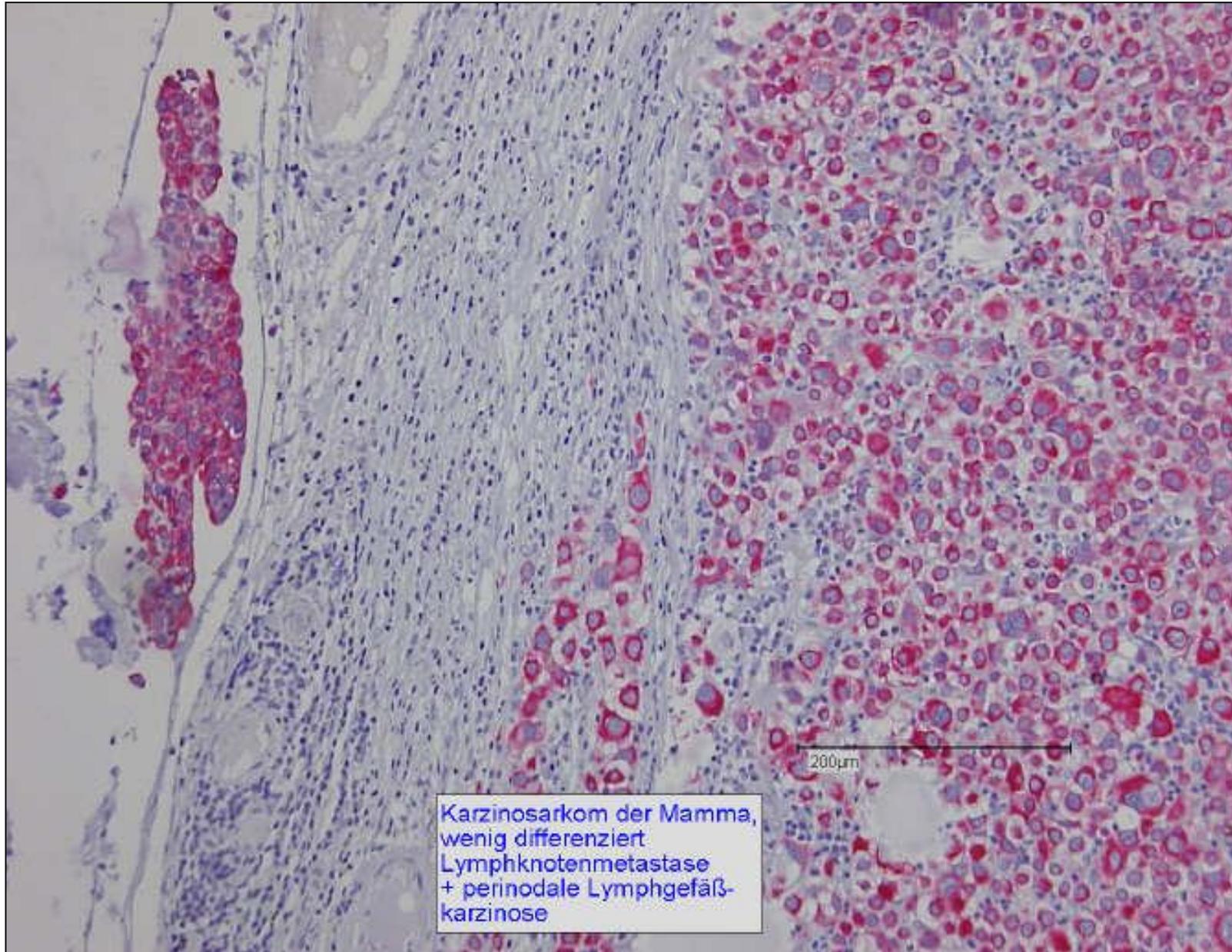

Karzinosarkom der Mamma,
wenig differenziert
Lymphknotenmetastase
+ perinatale Lymphgefäß-
karzinose

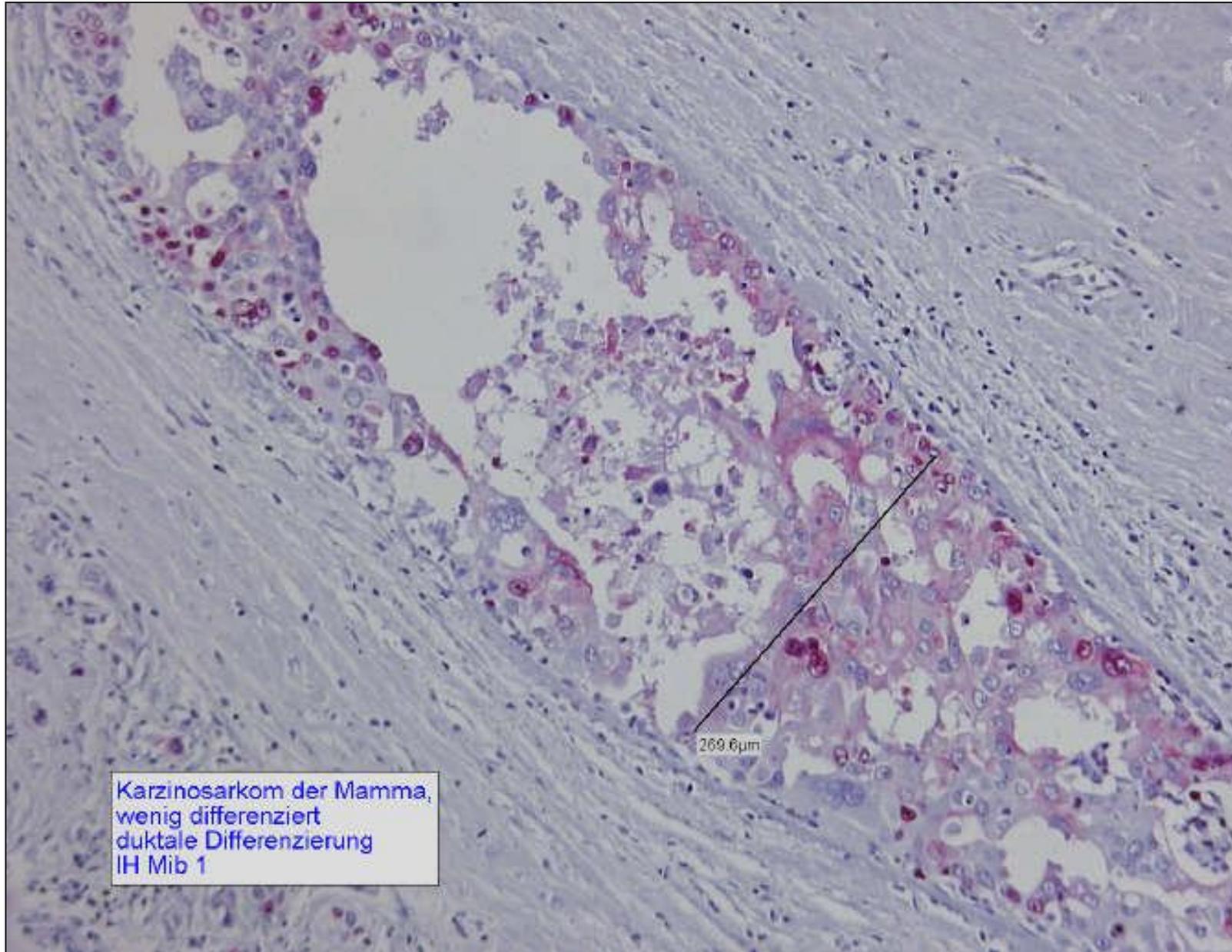

Karzinom der Mamma,
wenig differenziert
duktale Differenzierung
IH Mib 1



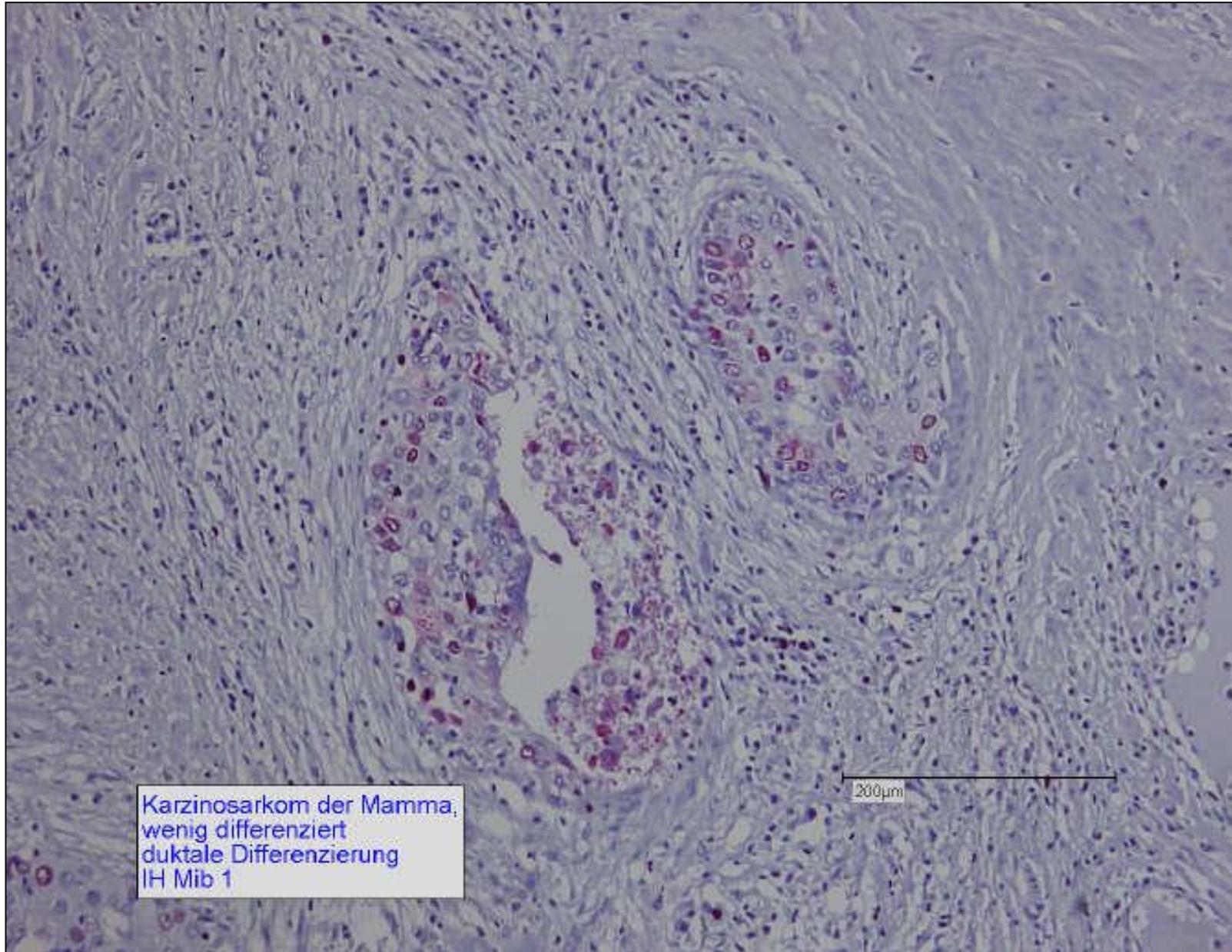

Karzinosarkom der Mamma,
wenig differenziert
duktale Differenzierung
IH Mib 1

200µm



Karzinosarkom der Mamma,
wenig differenziert
duktale Differenzierung
IH Mib 1

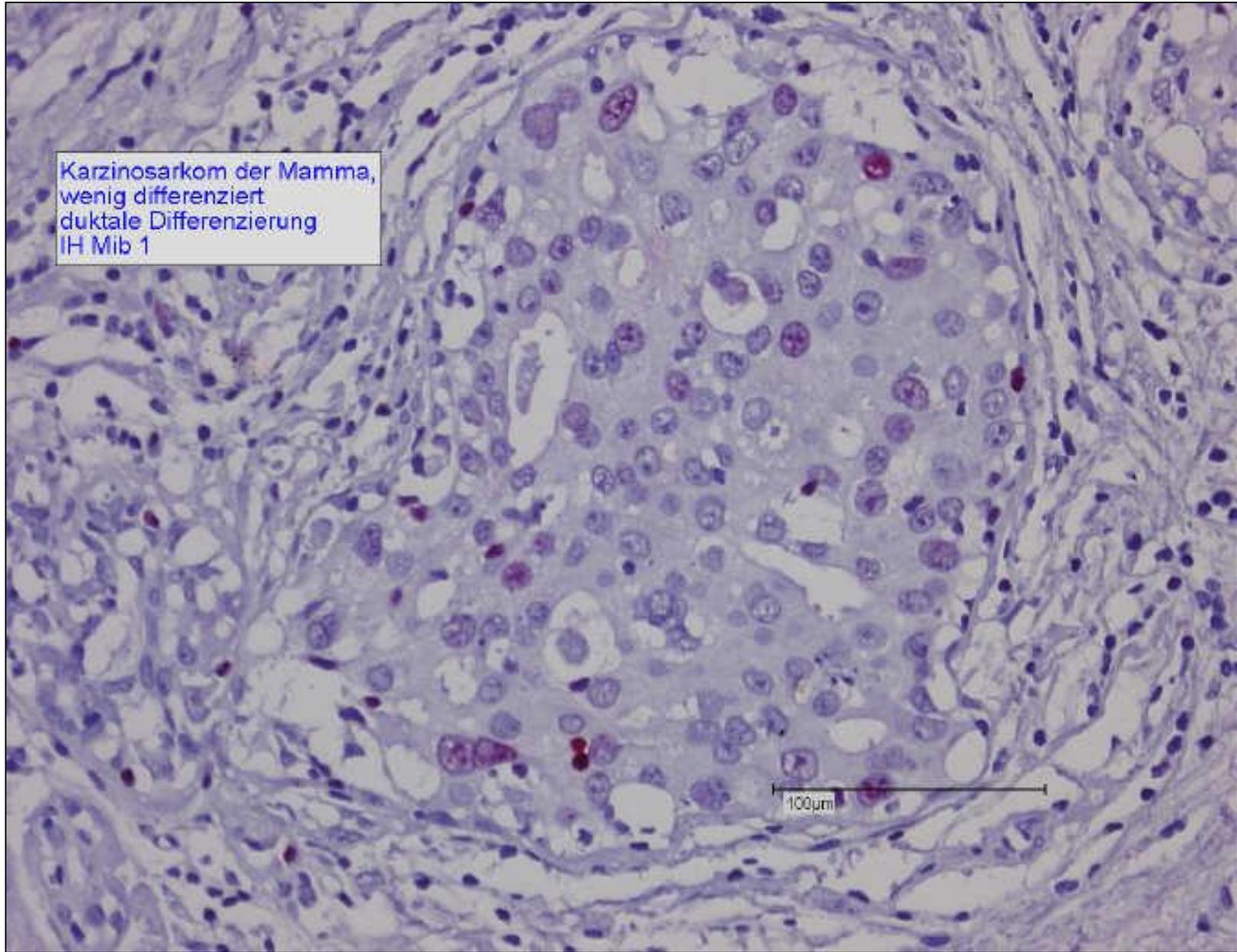

100µm

